Update on infantile hemangioma

Hye Lim Jung, MD, PhD

Department of Pediatrics, Kangbuk Samsung Hospital, Sungkyunkwan University School of Medicine, Seoul, Korea

The International Society for the Study of Vascular Anomalies classifies vascular anomalies into vascular tumors and vascular malformations. Vascular tumors are neoplasms of endothelial cells, among which infantile hemangiomas (IHs) are the most common, occurring in 5%-10% of infants. Glucose transporter-1 protein expression in IHs differs from that of other vascular tumors or vascular malformations. IHs are not present at birth but are usually diagnosed at 1 week to 1 month of age, rapidly proliferate between 1 and 3 months of age, mostly complete proliferation by 5 months of age, and then slowly involute to the adipose or fibrous tissue. Approximately 10% of IH cases require early treatment. The 2019 American Academy of Pediatrics clinical practice guideline for the management of IHs recommends that primary care clinicians frequently monitor infants with IHs, educate the parents about the clinical course, and refer infants with high-risk IH to IH specialists ideally at 1 month of age. High-risk IHs include those with life-threatening complications, functional impairment, ulceration, associated structural anomalies, or disfigurement. In Korea, IHs are usually treated by pediatric hematologyoncologists with the cooperation of pediatric cardiologists, radiologists, dermatologists, and plastic surgeons. Oral propranolol, a nonselective beta-adrenergic antagonist, is the firstline treatment for IHs at a dosage of 2-3 mg/kg/day divided into 2 daily doses maintained for at least 6 months and often continuing until 12 months of age. Topical timolol maleate solution, a topical nonselective beta-blocker, may be used for small superficial type IHs at a dosage of 1-2 drops of 0.5% gelforming ophthalmic solution applied twice daily. Pulse-dye laser therapy or surgery is useful for the treatment of residual skin changes after IH involution.

Key words: Hemangioma, Propranolol, Vascular disease, Vascular malformation

Key message

- Infantile hemangiomas (IHs) are the most common benign vascular tumors, occurring in 5%–10% of infants.
- IHs are characteristically not present at birth but are usually diagnosed at 1–4 weeks of age, rapidly proliferate until 5

months of age, and then spontaneously involute.

- High-risk IHs (10%) require early treatment from 1 month of age.
- Oral propranolol, a nonselective beta-blocker, is the first-line treatment for IHs.

Introduction

During the past decade, there have been great advances in the biology, classification, terminology, diagnosis, and treatment of vascular anomalies (VAs). The International Society for the Study of Vascular Anomalies (ISSVA; https://www.issva.org) published the ISSVA classification for VA in 2014 and revised version in 2018, which classifies VA into 2 large categories of vascular tumors and vascular malformations.¹⁻⁷ Vascular tumors are defined as vascular neoplasms caused by the proliferation and hyperplasia of abnormal endothelial and other vascular cells, while vascular malformations are defined as congenital developmental disorders consisting of capillary, lymphatic, venous, and arterial vessel formation.²⁻¹⁰ Vascular tumors feature increased endothelial turnover (mitosis), while vascular malformations do not.³

Infantile hemangiomas (IHs) are the most common vascular tumor and the most common benign tumor of infancy, developing in 5%-10% of infants.^{5,8-13)} Pathologically, IHs are glucose transporter-1 protein (GLUT-1)-positive, the expression of which distinguishes them from other vascular tumors or vascular malformations.^{5,7,8,10,11)} IHs are clinically characterized by a proliferative phase followed by an involutive phase.^{10,14,15} Because of the spontaneous involution, most IHs do not require treatment, but about 10% of cases require early treatment due to size, location, and complications.9,11-13) Since 2015, IH management guidelines have been published in Europe, America, Australia, and Japan.^{12,13,16-18)} The American Academy of Pediatrics (AAP) published its first clinical practice guideline (CPG) for the management of IHs in 2019, which recommends that pediatricians and other primary care clinicians frequently monitor infants with IHs during the first few weeks and months of life to screen for growth and complications, educate the parents

⊠ Email: hl.jung@samsung.com, https://orcid.org/0000-0003-0601-510X Received: 16 December, 2020, Revised: 4 May, 2021, Accepted: 14 May, 2021

Corresponding author: Hye Lim Jung, MD, PhD, Department of Pediatrics, Kangbuk Samsung Hospital, Sungkyunkwan University School of Medicine, 29 Saemunan-ro, Jongno-gu, Seoul 03181, Korea

This is an open-access article distributed under the terms of the Creative Commons Attribution Non-Commercial License (http://creativecommons.org/licenses/by-nc/4.0/) which permits unrestricted non-commercial use, distribution, and reproduction in any medium, provided the original work is properly cited. Copyright © 2021 by The Korean Pediatric Society

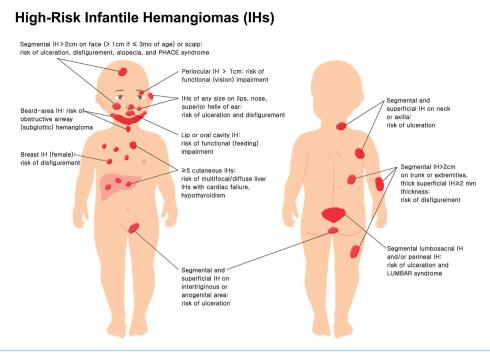

Graphic abstract

about the clinical course, and refer infants with potentially problematic IHs to IH specialists as early as 1 month of age.¹¹⁾ Potentially problematic or high-risk IHs include those with lifethreatening complications, functional impairment, ulceration, associated structural anomalies, and disfigurement.¹¹⁻¹³⁾ Primary care clinicians are also recommended the referral to IH specialists when the IH diagnosis is uncertain and requires differentiation from other vascular tumors or vascular malformations.^{9,11,13)} Imaging modalities such as ultrasonography (US) with Doppler, magnetic resonance imaging (MRI), and/or magnetic resonance angiography (MRA) may be used to diagnose IHs and monitor their treatment response.^{9,11-13)} In Korea, IHs are usually treated by pediatric hematology-oncologists with the cooperation of pediatric cardiologists, radiologists, dermatologists, and plastic surgeons.¹⁹⁻²²

The AAP CPG for the management of IHs recommends oral propranolol, an oral nonselective beta-adrenergic antagonist, as the present gold standard treatment for high-risk IHs at a dosage of 2–3 mg/kg/day divided into 2 daily doses maintained for at least 6 months.¹¹⁾ This AAP CPG also approves topical timolol maleate, a topical nonselective beta-blocker, for the treatment of some small, thin, superficial IHs at a dose of 1–2 drops of 0.5% gel-forming ophthalmic solution applied twice daily.¹¹⁾ Pulse-dye laser therapy (PDL) or surgery are recommended for the treatment of residual skin changes after IH involution but may be used earlier to treat selected cases of IHs.^{9,11,12,16}

ISSVA classification of VAs

The ISSVA classification of VA better explains the termi-

nologies, biology, and clinical characteristics of VA, including vascular tumors and vascular malformations, and is now considered the clinical gold standard for the care of patients with VA.¹⁾ The 2018 ISSVA classification for VA is summarized in Table 1.1) Vascular tumors are classified as benign, locally aggressive or borderline, or malignant.^{1,5)} Benign vascular tumors include IHs, congenital hemangiomas (CHs), tufted hemangioma, spindle-cell hemangioma, epithelioid hemangioma, and pyogenic granuloma (also known as lobular capillary hemangioma). CHs are further classified as rapidly involuting CH (RICH), noninvoluting CH (NICH), and partially involuting CH (PICH) depending on their clinical progression. Locally aggressive or borderline vascular tumors include Kaposiform hemangioendothelioma, other hemangioendotheliomas, and Kaposi sarcoma. Malignant vascular tumors include angiosarcoma and epithelioid hemangioendothelioma. Vascular malformations are classified as simple or combined vascular malformations, of the major vessels, and vascular malformations associated with other anomalies.^{1,2)} Simple vascular malformations are subgrouped as slow blood flow (capillary, lymphatic, venous malformations [VMs]) or fast blood flow (arteriovenous malformations [AVMs], arteriovenous fistula) depending on the blood flow.^{1,2)}

VA can be associated with hematologic disorders such as thrombocytopenia and/or consumption coagulopathy, some of which cause life-threatening Kasabach-Merritt phenomenon (KMP; the combination of rapidly enlarging hemangioma, thrombocytopenia, microangiopathic hemolytic anemia, and acute or chronic consumption coagulopathy with D-dimer elevation) (Table 2).¹⁾ Tufted angioma or Kaposiform hemangio endothelioma, rather than IHs, cause KMP and require emergency referral.^{5,8,23-25)}

Table 1. The 2018 International Society for the Study of Vascular Anomalies (ISSVA) classification for vascular anomalies

Vascular anomaly				
Vascular tumor	Vascular malformation			
Benign Infantile hemangioma	Simple	Combined	Of major named vessels	Associated with other anomalies
Congenital hemangioma - Rapidly involuting (RICH) - Noninvoluting (NICH) - Partially involuting (PICH) Tufted angioma Spindle-cell hemangioma Epitheloid hemangioma Pyogenic granuloma (also known as lobular capillary hemangioma) Locally aggressive or borderline Kaposiform hemangioendothe- lioma Other hemangioendotheliomas Kaposi sarcoma Epitheloid hemangioendothelioma	Low-flow - Capillary malformations (CM) - Lymphatic malformations (LM) - Venous malformations (VM) High-flow - Arteriovenous malformations (AVM) - Arteriovenous fistula (AVF)	CVM, CLM LVM, CLVM CAVM CLAVM Others	Affect - Lymphatics - Veins - Arteries Anomalies of - Origin - Course - Number - Length - Diameter (aplasia, hypoplasia, stenosis, ectasia/aneurysm) - Valves - Communication (AVF) - Persistence (of embryonal vessel)	Klippel-Trenaunay syndrome Parkes Weber syndrome Servelle-Martorell syndrome Limb CM+congenital nonpro- gressive limb overgrowth Maffucci syndrome Macrocephaly-CM (M-CM/ MCAP) Microcephaly-CM (MICCAP) CLOVES syndrome Proteus syndrome Bannayan-Riley-Ruvalcaba syndrome CLAPO syndrome

CVM, capillary-venous malformation; CLM, capillary-lymphatic malformation; LVM, lymphatic-venous malformation; CLVM, capillary-lymphatic-venous malformation; RICH, rapidly involuting congenital hemangioma; CAVM, capillary-arteriovenous malformation; NICH, noninvoluting congenital hemangioma; CLAVM, capillary-lymphatic-arteriovenous malformation; NICH, noninvoluting congenital hemangioma; CLAVM, capillary-lymphatic-arteriovenous malformation; PICH, partially involuting congenital hemangioma; MCAP, megalencephaly capillary malformation; PICH, partially involuting congenital hemangioma; MCAP, megalencephaly capillary malformation; CLOVES, congenital lipomatous overgrowth+vascular malformations+epidermal nevi+skeletal/ scoliosis and spinal abnormalities; CLAPO, lower lip CM+face and neck LM+asymmetry and partial/generalized overgrowth.

Table 2. Vascular anomalies possibly associated with hematologic disorders (thrombocytopenia and/or consumptive coagulopathy)

Vascular anomaly	Hematological disorders
Tufted angioma Kaposiform hemangioendothelioma	Kasabach-Merritt syndrome: profound and sustained thrombocytopenia with hypofibrinogenemia, microangiopathic hemolytic anemia, consumption coagulopathy and D-dimer elevation
Rapidly involuting congenital hemangioma	Transient mild/moderate thrombocytopenia, +/- consumption coagulopathy and D-dimer elevation
Venous malformations/lymphatic-venous malformations	Chronic LIC with D-dimer elevation, +/- hypofibrinogenemia, and +/- moderate thrombocytopenia (may progress to DIC after trauma or operation)
Lymphatic malformations	Chronic LIC with D-dimer elevation and +/- mild to moderate thrombocytopenia (consider Kaposiform lymphangiomatosis) (may progress to DIC after trauma or operation)
Multifocal lymphangioendotheliomatosis with thrombocytopenia/ cutaneovisceral angiomatosis with thrombocytopenia	Sustained, fluctuating, moderate to profound thrombocytopenia with gastroin- testinal tract bleeding or pulmonary hemorrhage
Kaposiform lymphangiomatosis	Mild/moderate thrombocytopenia, +/- hypofibrinogenemia, and D-dimer elevation

LIC, localized intravascular coagulopathy; DIC, disseminated intravascular coagulation.

Infantile hemangiomas

IH is a benign vascular tumor with abnormally increased proliferation of vascular endothelial cells and aberrant blood vessel architecture.^{5,11-13,16,26)}

Epidemiology of IH

IH is the most common vascular tumor and most common benign tumor of infancy, developing in 5% of infants and in up to 10% of Caucasian infants.^{5,11-13,16,26} IHs develop more commonly in cases of female infants (female to male ratio, 1.4:1 to 3:1), twins, Caucasians, premature infants, low birth weight infants (up to 30% of infants with a birth weight < 1 kg), multiple pregnancies, increased maternal age, preeclampsia, placental anomalies (placenta previa, placental abruption, abnor-

www.e-cep.org

mal insertion of the umbilical cord), and a family history of IH in a first-degree relative.^{9,11-13,16,27)}

Pathogenesis of IH

The pathogenesis of IH has not yet been completely defined, and current studies support several hypotheses. The first hypothesis is the somatic mutation of hemangioma stem cells (HemSC) and upregulation of angiogenic vascular endothelial growth factor receptor (VEGFR) signaling. This theory suggests that IH is derived from CD34+/CD133+ endothelial progenitor cells (EPCs) or HemSC, which differentiate into GLUT-1–positive endothelial cells under the influence of mediators of EPCs and vasculogenesis (e.g., VEGF-A, VEGFR-2, and hypoxia-inducible factor [HIF-1 α]).^{11,13,16,28-30} Increased VEGF and HIF-1 α levels are observed in IH patients.^{13,27} The

second hypothesis is the placental theory, which suggests that IH is derived from embolized placental cells.^{13,28,29)} GLUT-1 expression in IHs, placental syncytiotrophoblast microvilli, and placental basement membranes and the clinical characteristics of rapid proliferation followed by gradual involution in IHs, which are similar to placentae, support this placental cell embolization theory.^{13,28,29} The third hypothesis is the tissue hypoxia-induced vascular proliferation theory, which suggests that the induction and proliferation of EPCs are stimulated by hypoxic conditions (preterm, low birth weight, increased maternal age, placental anomalies) mediated by HIF-1a.^{13,28-30)} Tissue hypoxia induces neovascularization and angiogenesis by stimulating the expression of angiogenic factors such as VEGF and basic fibroblast growth factor (bFGF), on EPCs.^{5,7,11,21,27}) VEGF may be the most potent angiogenic factor involved in the pathogenesis of IH, stimulating endothelial cell proliferation and mobilization through matrix metalloproteinases.²⁷⁾ The fourth hypothesis is the renin-angiotensin system theory, which suggests that the proliferation of IH-derived blast cells is induced by angiotensin (AT) II stimulated indirectly by high renin levels. Renin converts angiotensinogen to AT I, which leads to high levels of AT II.7,28) High renin levels in infants and high-risk groups of IH patients and the expression of angiotensin-converting enzyme and AT II receptor 2 on the endothelium of proliferating IHs support this theory.²⁸⁾ The mechanism of β-adrenergic blockers inducing the accelerated involution of IHs may be associated with the blocking of β 1-adrenergic receptors in the kidney, leading to the inhibition of renin release.7,28)

Clinical characteristics of IH

IHs are not present at birth, usually develop during the first 1–2 weeks of age, rapidly proliferate during the first 1–3 months of age, finish proliferating at 5 months of age, and then spontaneously and slowly involute into the adipose and fibrous tissue until around 4 years of age but sometimes up to 10 years of age.^{9,11-15,26,31,32} Segmental IHs and large focal IHs, especially the deep type or those located in the parotid gland, may show an

extended growth period late during the second and third years of age. $^{11,13)}$

IHs are most frequently located in the head and neck region (60%), followed by the trunk (25%) and the extremities (15%).²⁶ IHs usually develop in the skin involving the epidermis, dermis, and subcutaneous fat but rarely in the internal organs such as the liver, gastrointestinal tract, respiratory tract, brain, or other organs. Large visceral IHs, especially hepatic IHs, may be complicated by hypothyroidism due to inactivation of thyroid hormones by type 3 iodothyronine deiodinase in IH tissues.³³ Visceral hemangiomas are usually associated with large segmental or multifocal cutaneous IHs.¹⁶

Depending on the depth of the lesion from the skin's surface, IHs are classified as superficial, deep, or mixed (superficial+deep) types or reticular/abortive/minimal growth types.^{1,11,16,26} Superficial IHs are usually located in the epidermis and dermis with little or no involvement of the subcutaneous fat, bright red in color, and formally termed "strawberry hemangiomas."11) Deep IHs are located deep below the skin's surface, more diffuse, and less well-defined than the superficial type, covered with skin, may be a normal skin color or have a bluish hue, and are formally termed "cavernous hemangiomas."11) The terms "strawberry hemangiomas" or "cavernous hemangiomas" are not used to describe IHs anymore.¹¹⁾ Mixed or combined type IHs are hemangiomas containing both superficial and deep components. Deep type IHs or mixed type IHs with deeper soft tissue components often present at later age such as 1-2 months of age or later.¹¹⁾ There is a subset of IHs with minimal or arrested growth (IH-MAGs) that typically present as a patch of reticulated telangiectasia and can be misdiagnosed as a port-wine stain or other vascular birthmark.11,34) IH-MAGs can be complicated by ulceration or even structural anomalies if showing segmental patterns.¹¹⁾

Depending on the anatomic appearance, IHs are described as having localized or focal, segmental, indeterminate, or multifocal patterns.^{1,11,16,26} Localized or focal IHs are the most common pattern, well-circumscribed focal lesions appearing to rise from a point, and segmental IHs are plaque-like extensive IHs measuring often larger than 5 cm in diameter.¹⁶ Indeterminate

High-risk IHs	Clinical findings and location
Life-threatening complications	Obstructive airway IH (subglottic IH) Hepatic IH with heart failure and/or thyroid dysfunction (multiple cutaneous IH >5) IH with profuse bleeding
Functional impairment	Periocular IH > 1 cm IH involving lip or oral cavity
Ulceration	Segmental and superficial IH, IH on lip, columella, superior helix of ear, neck, anogenital area, axillae
Associated with structural anomalies	PHACE syndrome (segmental IH of face or scalp) LUMBAR syndrome (segmental IH of lumbosacral and/or perineal area)
Disfigurement	Segmental IH on face or scalp Facial IH: nose, lip, other facial location ≥2 cm (>1 cm if ≤3 mo of age) Scalp IH >2 cm Neck, trunk, extremity IH >2 cm Breast IH (female)

Table 3. High-risk infantile hemangiomas requiring early medical treatment

IH, infantile hemangioma.

IHs are not clearly localized or segmental and often called partial segmental.¹⁶ Multifocal IHs are multiple discrete IHs located at multiple distant sites.¹⁶

High-risk group IH

Primary care clinicians should identify the high-risk IH group before 3 months of age, ideally at 1 month of age, and transfer them to hemangioma specialists for further evaluation and early treatment. Potentially problematic or high-risk IH groups with consideration for early treatment are IHs those with: (1) life-threatening complications, (2) functional impairment, (3) ulceration, (4) associated structural anomalies (upper body [PHACE syndrome], lower body [LUMBAR syndrome]), or (5) possible permanent disfigurement (Table 3).^{9,11-13)}

IHs with life-threatening complications include obstructive airway hemangiomas such as subglottic hemangiomas (Fig. 1),³⁵⁻³⁸⁾ hepatic IHs associated with high-output congestive heart failure and hypothyroidism,^{39,40)} and profuse bleeding from ulcerated IHs.¹¹⁾ Subglottic hemangiomas are diagnosed

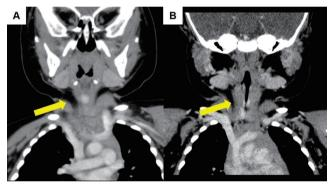

Fig. 1. A 6-month-old boy diagnosed with subglottic laryngeal and superficial type cutaneous infantile hemangioma at diagnosis and after treatment with oral propranolol. He presented with chronic inspiratory stridor that had developed at 1 month of age and progressively aggravated until 6 months of age. Inspiratory stridor disappeared after 3 days of oral propranolol treatment at a dosage of 3 mg/kg/day #2. Computed tomography scan of subglottic laryngeal hemangioma (A) at diagnosis: 1.3 cmx0.7 cmx0.85 cm; and (B) after 1 month of treatment with oral propranolol: 0.8 cmx0.7 cmx0.8 cm (indicated with yellow arrows).

at mean age of 4 months, and patients present with progressive biphasic stridor, a barking cough, and dyspnea, and they may be misdiagnosed with congenital laryngeal stridor or infectious croup.^{11,13,16} Approximately 50% of subglottic hemangiomas have a cutaneous hemangioma.¹¹⁾ Segmental IHs of the lower face ("beard distribution") or anterior neck and oral and/or pharyngeal mucosal IHs are risk factors for obstructive airway hemangiomas.^{11-13,16} Hepatic hemangiomas present as focal, multifocal, or diffuse types.^{8,11)} Hepatic IHs usually present as a multifocal or diffuse hepatic distribution, whereas congenital hepatic hemangiomas present as a focal hepatic lesion.⁸⁾ Multiple IHs are usually asymptomatic, but some are associated with high-flow macrovascular shunting causing high-output cardiac failure.^{8,11,13} Diffuse hepatic IHs are rare but present as severe hepatomegaly leading to abdominal compartment syndrome causing abnormal ventilation and renal failure due to renal vein compression.^{11-13,39-41)} In cases of multiple or diffuse hepatic IHs, hypothyroidism can occur due to inactivation of the thyroid hormones by type 3 iodothyronine deiodinase in the IH tissue; therefore, thyroid function testing is required.^{8,11,13,16} Hepatic IHs are usually associated with ≥ 5 multifocal cutaneous IHs.^{8,13,16)}

IHs with possible functional impairments are periocular, nasal, neck, lip, or oral cavity IHs (Fig. 2).^{11,13,16}) Functional impairments such as visual disturbances, including mechanical ptosis, strabismus, anisometropia, or astigmatism, leading to the development of amblyopia, may occur in periocular IHs, especially in cases of upper eyelid IHs larger than 1 cm.^{11-13,42-44}) Functional impairments such as feeding problems may occur in cases of lip, oral cavity, or airway IH, leading to failure to thrive. ^{11,13,16,45})

Skin or mucosal ulceration is the most common complication of IHs, occurring in 5%–21% of referred IHs and causing pain, bleeding, secondary infection, scarring, and disfigurement.^{46,47} Ulceration is the most common complication of IHs, occurring in 10% of IHs and 15%–25% of referred IHs.^{11,13,16} Ulceration usually develops in infants younger than 4 months of age during the period of rapid proliferation, frequently in superficial or mixed types or segmental IHs located on the scalp, neck, ear helix, perioral, perineal, perianal, and intertriginous areas and

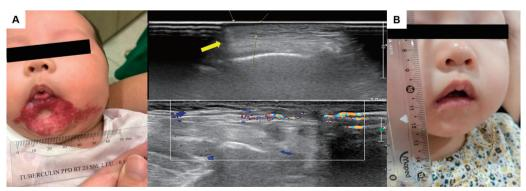

Fig. 2. Infantile hemangioma (IH) causing possible functional impairments. (A) A 1-month-old girl at the diagnosis of lip, chin and oral cavity (tongue, palate, gingiva) IH who presented with feeding difficulty (gross and ultrasonography with Doppler: indicated with yellow arrows). (B) Improved state of IH after 12 months of treatment with oral propranolol at dosage of 2 mg/kg/day #3. Written informed consent was obtained from patient's parents for publication.

can cause pain, bleeding, infection, and scarring.^{11,13,16)}

IHs with structural anomalies include PHACE syndrome and LUMBAR syndrome.^{11,16} PHACE syndrome or PHACES is a congenital anomaly with IHs characterized by posterior fossa brain malformations such as Dandy-Walker malformation or cerebellar hypoplasia (52%), hemangioma of large (diameter >5cm) segmental IHs involving the face, scalp, and/or neck (100%), arterial anomalies such as cerebrovascular aneurysms or stroke (90%), cardiac anomalies or coarctation of the aorta (67%), eve anomalies, and midline defects such as sternal cleft and/or supraumbilical raphe.^{11-13,16,48,49)} LUMBAR syndrome is another congenital anomaly with large segmental IHs involving the lower half of the body, such as the perineal, gluteal, or lumbosacral skin, often extending onto a unilateral lower extremity, undergrowth or overgrowth of the affected extremity, urogenital anomalies and ulceration, myelopathy, bony deformities, anorectal malformations, arterial anomalies, and renal anomalies.^{11-13,16,50)}

IHs with permanent disfigurement usually occur in largesized and facial IHs via rapid proliferation of IHs and scarring or distortion of landmarks such as the nose or lip.¹¹⁻¹³ Segmental IHs on the face and scalp; facial IHs in the nose or lips; any facial IHs ≥ 2 cm or > 1 cm in an infant ≤ 3 months of age; those > 2cm on the scalp, neck, trunk, or extremity; superficial IH ≥ 2 mm in thickness; or on the breast in female infants requires treatment to prevent permanent disfigurement (Fig. 3).¹¹⁻¹³

Diagnosis of IH

Most IHs can be diagnosed clinically through history taking and physical examinations. At the first clinic visit, the documented history should include birth history (gestation age, delivery type, birth weight, parity, single or twin pregnancy, maternal age), date (age) of onset or detection of hemangioma, period of proliferative growth, age at when the hemangioma stopped growing and started to regress, and the occurrence of complications such as ulceration or bleeding or infection (oozing).^{11,16,19-22)} A physical examination should be performed initially and at every outpatient clinic visit at 1- to 3-month intervals and include vital signs, body weight and height, systemic physical examinations, and the details of the hemangiomas such as location, number, color, long diameter, thickness, consistency, and signs of involution to the adipose and fibrous tissue.^{12,19-22,51)} Hemangiomas should be photographed serially at the first visit, at every follow-up visit, and at 3 and 6 months after the discontinuation of treatment for comparison.^{12-14,19-22)} Response to treatment can be evaluated clinically using the visual analogue scale (VAS) for superficial IHs for color, longest diameter, and thickness, with each score ranging from 0 (indicating no change) to 3 (indicating complete resolution) (Table 4).^{16,21,22,52)} Therapeutic outcomes are graded as excellent response (VAS 7-9), good (VAS 4-6), poor response (VAS 1-3), and no response

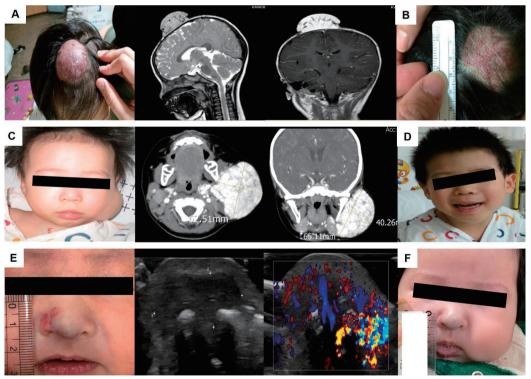

Fig. 3. Infantile hemangiomas (IHs) causing possible permanent disfigurement. (A) 17-month-old girl at the diagnosis of a large scalp IH with long diameter of 4 cm and thickness of 2 cm (gross and magnetic resonance imaging [MRI]). (B) Improved state of scalp IH after 12 months of treatment with oral propranolol at a dosage of 2 mg/kg/day #3. (C) A 9-month-old boy at the diagnosis of a large left cheek IH with long diameter of 6.6 cm and thickness of 4.0 cm (gross and MRI). (D) Improved state of cheek IH after 12 months of treatment with oral propranolol at a dosage of 2 mg/kg/day #3. (E) A 52-day-old girl at the diagnosis of nose IH (gross and ultrasonography with Doppler). (F) Improved state of the nose IH after 1 month of treatment with oral propranolol at a dosage of 3 mg/kg/day #2. Written informed consents were obtained from patients' parents for publication.

Table 4. Visual analogue scales used to evaluate treatment response of superficial hemangiomas

Score	Color	Longest diameter	Thickness
0	No change (intense red)	No change	No change
1	Decreased (red or purple)	Decrement < 50%	Decrement < 50%
2	Pink	Decrement ≥ 50%	Decrement ≥ 50%
3	Telangiectasia or fibrous scar	Completely involuted	Flat

Table 5. Summary of characteristics and treatment of vascular tumors

Vascular tumor	Pathology	Clinical findings	Imaging	Treatment
Infantile hemangioma	GLUT-1 positive, WT-1, CD31, CD34 and LYVE-1 positive, D2- 40 and Prox-1 negative; proli- ferative phase: PCNA+++, VEGF+++, bFGF+++; involutive phase: PCNA-, VEGF+, bFGF++	Solid vascularized well-defined mass, cutaneous lesions present as red patches (superficial), or covered with skin (deep) with or without blue hue Not present at birth and appear 1–4 weeks of age. Pattern: focal/multifocal/segmental/indeter- minate Types: superficial/deep/mixed reticular/abortive/ minimal growth	US with Doppler: solid mass with sharp margin and high- flow vascularity MRI: well-delineated homo- geneous signal mass, T1 iso- intense to muscle, T2 hyper- intense to muscle, flow voids MRA: fast-flow, tumor blush	Oral propranolol Topical timolol maleate PDL
Congenital hemangioma	GLUT-1 negative; WT-1, CD31, and CD34 positive; D2-40, LYVE-1, and Prox-1 negative	Solid vascularized less well-defined mass, blue- red with telangiectasia on surface and may have a pale rim. Present at birth and do not proliferate. RICH/NICH/PICH	US with Doppler: solid mass with high-flow vascularity and less well-delineated margin	Same as infantile he mangioma
Tufted angioma (TA)/ Kaposiform heman- gioendothelioma (KHE)	GLUT-1 negative; CD31, D2-40 and Prox-1 positive; focally positive for CD34 and LYVE-1	 TA and KHE are understood as a spectrum of same disease. TA: more superficial and milder form KHE: locally aggressive vascular tumors complicated by life-threatening Kasabach-Merritt phenomenon Rapidly expanding red blue firm mass without sharp margins on the extremities > trunk, head and neck, retroperitoneum, with purpura, ecchymoses, lymphedema 	MRI: diffuse infiltrating mass permeating all soft tissue structures, T1 isointense to muscle, T2 hyperintense to muscle, septal enhancement MRA: fast-flow, tumor blush	Interferon Vincristine
Pyogenic granuloma (lobular capillary he- mangioma)	GLUT-1 negative; WT-1, CD31 and CD34 positive; D2-40, LYVE-1 and Prox-1 negative	Small (1 cm) red, glistening, pedunculated vascular papule on face, arms and hands. Easy bleeding.	MRI: T1 isointense to muscle, homogeneous enhancement	Observation Surgery
Kaposi sarcoma	Immunoreactivity for HHV-8 viral antigen is pathognomonic.	Low-grade malignant vascular tumor of 4 types (classical, iatrogenic, AIDS-related, African/ endemic) induced by HHV-8 infection. Sharply demarcated dermal patches or plaques or nodules, later plaque-like infiltrates of skin and subcutaneous tissue (cutaneous manifestations), cervical and oropharyngeal lymphadenopathy, visceral manifestations	manifestations. MRI: marked contrast enhan- cement	Cryotherapy
Epithelioid hemangio- endothelioma	CD31 and factor VIII positive; variably positive for CD34; epitheloid endothelial cells within a hyalinized or myxoid stroma	Malignant tumor arising from the endothelium of medium to large blood vessel, and occur in the soft tissue of the extremities, rarely in head and neck, may involve liver, spleen, lung, bone and lymphatic tissue. Red-brownish plaque or nodule (cutaneous lesions) Peak incidence in 30–49 years of age, rare in children	MRI: solid mass with ill-defined margins, T1 isointense to muscle, T2 moderate hyper- intense to muscle MRA: slow-flow	Surgery
Angiosarcoma	CD31, CD34, and factor VIII posi- tive; necrosis and hemorrhage common; can be GLUT-1 positive	Highly malignant sarcoma arising from vascular endothelial cells in any part of the body, with frequent lung metastasis. Diffuse infiltrating mass. Risk factors: chronic lymphedema, postsurgery, postradiotherapy, arsenic, vinyl chloride, neurofibromatosis NF-1, BRCA1/2 mutations, Mafucci syndrome, Klippel-Trenaunay syn- drome Peak incidence in 50–69 years of age, rare in children	MRI: diffuse inhomogeneous highly vascularized mass, infiltrating all tissue types, T1 isointense to muscle, T2 hyper- intense to muscle with central necrosis MRA: slow-flow Chest CT: lung metastasis PET: helpful for differential dia- gnosis	Chemotherapy

GLUT-1, glucose transporter-1 protein; WT-1, Wilms tumor-1; LYVE-1, lymphatic vessel endothelial hyaluronan receptor 1; D2-40, podoplanin; Prox-1, prospero homeobox protein 1; PCNA, proliferating cell nuclear antiger; VEGF, vascular endothelial growth factor; bFGF, basic fibroblast growth factor; US, ultrasonography; MRA, magnetic resonance angiography; PDL, pulsed-dye laser therapy; RICH, rapidly involuting congenital hemangioma; NICH, noninvoluting congenital hemangioma; PICH, partially involuting congenital hemangioma; MRI, magnetic resonance imaging; HHV-8, human herpes virus-8; PET, positron emission tomography; FDG, fluorodeoxyglucose; NF-1, neurofibromatosis-1; BRCA, breast cancer susceptibility gene; CT, computed tomography; T1, T1-weighted images; T2, T2-weighted images. (VAS 0).^{21,22)} The VAS scores are evaluated during treatment and at the last follow-up.^{21,22)}

US with Doppler is the imaging modality of choice for IH assessment and is recommended when the diagnosis of IH is uncertain, when IHs show explosive or prolonged growth without involution, to differentiate IHs from malignant vascular tumors or vascular malformations, when there are 5 or more cutaneous IHs, or when the association with anatomic abnormalities such as PHACE syndrome or LUMBAR syndrome is suspected.^{5,11-13,16} US with Doppler, a noninvasive modality without ionizing radiation exposure, can be performed on neonates and infants without sedation to efficiently assess IH size, extent, characteristics (cystic or solid), and vascularity.^{11,16}

On US with Doppler, IHs appear as well-defined solid masses with high-flow vascularity but without arteriovenous shunting (Table 5).^{3,5)} US with Doppler is also the imaging modality of choice for screening hepatic IHs, especially in cases of 5 or more cutaneous IHs, and for monitoring involution response to treatment.^{5,8,11-13,16,41,53})

MRI is recommended for infants with associated anatomic abnormalities such as PHACE syndrome or LUMBAR syndrome. Infants with a large (>5 cm in diameter) segmentally patterned facial or scalp IHs are at risk for PHACE syndrome, and MRI and/or MRA of the head and neck (including the aortic arch and brachiocephalic origin) and echocardiography are recommended for further evaluation.^{5,16,48} Infants with

large segmental IHs on the lower half of the body are at risk for LUMBAR syndrome, for which spine MRI is recommended, especially in the presence of sacral dimples, skin appendages, hair tufts, or lipomas. US and Doppler of the spine, pelvis, and abdomen can be performed to initially screen for LUMBAR syndrome in young infants with a corrected age of less than 6 months, but ultimately more sensitive MRI will be required to ensure the accurate diagnosis of spinal abnormalities.^{5,50} On MRI, IHs appear as well-delineated homogeneous solid masses with iso- to intermediate signals on T1-weighted images and intermediate to bright signal intensity on T2-weighted and proton density-weighted images (Table 5).^{5,11-13,16}

Biopsy and pathological diagnosis are rarely required when the hemangioma lesion is differentiated from a borderline or malignant vascular tumor.^{8,11}

Differential diagnosis of IH

IHs must be differentiated from other vascular tumors, including benign vascular tumors such as CHs, borderline vascular tumors such as Kaposiform hemangioendothelioma (Fig. 4), and malignant tumors such as angiosarcoma; their differences in pathology, clinical findings, imaging, and treatment are summarized in Table 5.^{3,5,25,26)} IHs must also be differentiated from vascular malformations; their differences in clinical charac-

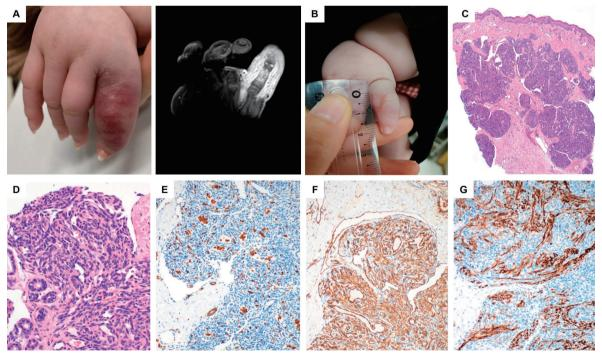

Fig. 4. Kaposiform hemangioendothelioma (KHE) on the left little finger. (A) A 1-month-old girl presented with a rapidly enlarging hemangioma of the left little finger that developed at birth (gross and magnetic resonance imaging). (B) Improved state of KHE after 1 month of treatment with oral propranolol and oral corticosteroid (prednisone). (C) Pathology show hypervascular and lobulated nodules infiltrating the dermis (hematoxylin-eosin, original magnification, ×40). (D) High power view showing closely packed spindle-shaped tumor cells with slit-like vascular lumens (hematoxylin-eosin, original magnification, ×400). (E) Immunohistochemical stains show negativity for glucose transporter-1 protein (original magnification, ×200). (F) CD34 stain is positive for the tumor cells of the lobules and small vascular channels (original magnification, ×200). Written informed consent was obtained from patient's parents for publication.

Characteristic	Infantile hemangioma	Vascular malformation
Age of occurrence	Not present at birth Develops between 1-4 weeks of life	Present at birth May not be detectable
Gender prevalence	Female prevalence (3:1)	No gender prevalence
Clinical course	Rapid proliferation 1–3 months, proliferation up to 5 months, followed by involution up to 4 years of age	Size increases with the child's growth Does not involute
Factors causing hemo- dynamic expansion	None	Growth, infection, trauma, hormonal changes (puberty, pregnancy)
Physical examination	No thrill, bruit, or pulsation	Thrill, bruit, or pulsation may be detected
Diagnosis	Clinical history, physical examination, clinical course Imaging: US with Doppler, MRI	Clinical history, physical examination, clinical course Imaging: MRI, MRA, US with Doppler, angiography
MRI	Well-delineated homogeneous solid mass with flow voids	VM and LM: hyperintense on T2 AVM: flow voids without parenchymal staining
Endothelial turn over	Increased, Mitosis (+)	Normal, Mitosis (-)
Immunohistochemistry	GLUT-1 positive Proliferative phase: VEGF+++, bFGF+++, PCNA+++, collagenase IV+++, urokinase++, TIMP1-, LYVE1/CD31+++ Involutive phase: VEGF+, bFGF++, PCNA-, collagenase IV-, urokinase++, TIMP1+++, LYVE-1/CD31-	GLUT-1 negative Barely detectable: PCNA, VEGF, bFGF, urokinase Variable expression: TIMP1 Negative expression: collagenase IV
Treatment	Active observation with education until complete involution 90% of IHs will involute completely by 4 years of age 10% need treatment Refer to IH specialists ideally by 1 month of age High-risk IHs: oral propranolol therapy Superficial small thin IHs: topical timolol maleate application Residual skin changes: PDL, surgery	Depend on site, size, stage and symptoms Painful and symptomatic lesions need treatment CM: PDL Superficial small nodular VM: surgery Large diffuse VM: compression stocking, sclerotherapy, sirolimus, surgery, laser ablation, embolization, LMW heparin LM: sclerotherapy, sirolimus AVM, AVF: embolization, surgery

US, ultrasonography; MRI, magnetic resonance imaging; MRA, magnetic resonance angiography; VM, venous malformation; LM, lymphatic malformation; T2, T2-weighted images; AVM, arteriovenous malformation; GLUT-1, glucose transporter-1 protein; VEGF, vascular endothelial growth factor; bFGF, basic fibroblast growth factor; PCNA, proliferating cell nuclear antigen; TIMP1, tissue inhibitor of metalloproteinase 1; LYVE1, lymphatic vessel endothelial hyaluronan receptor 1; IH, infantile hemangioma; CM, capillary malformation; PDL, pulse-dye laser therapy; LMW heparin, low-molecular-weight heparin; AVF, arteriovenous fistula.

teristics, imaging, pathology, and treatment are summarized in Table $6^{3,8,25,26}$

1. Congenital hemangioma

CHs are rare benign vascular tumors that differ from IHs, are characteristically present at birth as fully developed hemangioma, do not show a proliferative phase or growth after birth, and are pathologically GLUT-1-negative (Table 5).3,5,25,26) CHs present as less well-defined bluish-red plaques with telangiectasia on the surface or as a raised greyish tumor surrounded by a pale halo with multiple telangiectasia.^{5,25,26} RICH undergo a rapid involution phase and completely regress by 12-18 months of age, leaving fibrofatty residual tissue behind. 5,25,26) NICH do not show an involution phase; rather, they remain stable or grow proportionately with the child.^{5,25,26} Some CHs will decrease in size to a certain point and then remain stable and are known as PICH.^{5,25,26)} Other CHs, especially RICH, are extensive at birth and can be complicated by high-output cardiac failure, thrombocytopenia, and consumption coagulopathy, requiring early treatment. RICHs are treated the same as IHs, while NICH and PICH remain untreated or are surgically resected.^{3,5,26)}

2. Vascular malformations

Vascular malformations are congenital vascular defects of vascular morphogenesis caused by dysfunction during embryogenesis and vasculogenesis. Vascular malformations are present at birth, may not be detectable clinically, and do not show a proliferative or involutive phase after birth; rather, they grow proportionately with the child or expand hemodynamically due to infection, trauma, or hormonal changes (puberty, pregnancy) and are pathologically GLUT-1–negative. Vascular malformations can be diagnosed by physical examination, US with Doppler, MRI, and MRA (Table 6).^{3,5,8,10,26}

Capillary malformations (CMs) develop most commonly on the head and neck, are usually unilateral, and appear as wellcircumscribed pink to purple macular lesions of variable size. CMs may occur as a component of Sturge-Weber syndrome, Klippel-Trenaunay syndrome, and other syndromes such as CLOVES and Beckwith-Wiedemann (Table 1).^{1,3,10} CMs are treated with PDL beginning in infancy.^{17,18}

VMs appear as nodular type masses of venules that diffuse to large superficial (resembling varicose vein) or deep VMs (Fig. 5).^{2-5,7,8,10}) Chronic slow-flow VMs are at high risk of localized intravascular coagulation with consumption coagulopathy, which may be aggravated by infection, trauma, or hormonal changes (puberty, pregnancy).^{3,8,10} Large VMs may be associated with pulmonary emboli.⁸) Painful or symptomatic VMs may be treated with sclerotherapy with the administration of sclerosing agents (OK432 [Picibanil], ethanol, bleomycin, sodium tetradecyl sulfate), sirolimus (mammalian target of rapamycin inhibitor),

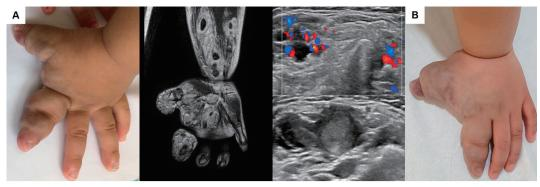

Fig. 5. A 3-year-old boy diagnosed with venous malformation (VM) of the left hand complicated by localized intravascular coagulopathy (LIC). The VM was present at birth and grew with the child, accompanied by increasing pain. (A) VM with LIC at the time of diagnosis (gross, magnetic resonance, and ultrasonography with Doppler), (B) VM with LIC after 12 months of treatment with oral propranolol at a dosage of 2 mg/kg/day #2. After treatment, the VM did not decrease in size, but the pain subsided. The patient is able to do exercises using both hands freely as well as play piano. Written informed consent was obtained from patient's parents for publication.

surgical excision, laser ablation, or embolization.^{3,5,8,27,54-56}) The use of low-molecular-weight heparin is recommended in highrisk VM patients before and after the procedure to reduce both hemorrhagic and thrombotic complications.⁸) Compression stockings (20–30 mmHg), hydrotherapy, and lymphatic massage can be used as adjunctive therapy.^{3,8}) Oral contraceptives are contraindicated in patients with VMs due to the thrombosis risk.⁸)

Lymphatic malformations (LMs) are malformation of the lymphatic channels that consist of dilated lymphatic channels or cysts lined by lymphatic endothelial cells, and occur most frequently in the head, neck, and axilla.^{2-5,7,8)} LMs are classified as macrocystic, microcystic, or mixed depending on cyst size.¹⁾ Localized macrocystic LMs are effectively treated with sclerotherapy with sclerosing agents (doxycycline, OK432, ethanol, bleomycin, sodium tetradecyl sulfate), those involving the skin and mucosa may be treated with PDL, and those that are complicated or extensive can be treated with sirolimus alone or in combination with sclerotherapy.^{3,5,8,27,55-57})

AVMs are direct connections of arteries to veins that bypass the capillary bed.^{2-5,7,8)} AVMs of the skin are very rare, present as reddish-pink patches progressing to a deep red color with skin thickening, and can be diagnosed by arterial palpation. As some AVMs are progressive, leading to significant morbidity and even mortality, an early diagnosis and multidisciplinary team approach are necessary. AVMs and arteriovenous fistula are treated with embolization and/or surgery.^{3,5,17,18,27)}

Treatment of IH

The majority of IHs involute spontaneously and do not require treatment, especially when small, superficial, located in areas covered by hair or clothing, or unlikely to cause disfigurement or other complications.^{5,11} However, primary care clinicians should actively observe neonates or infants with hemangioma at frequent intervals during the first few weeks and months of life and educate parents about the natural course, complications, and psychosocial impact of IHs.¹¹⁻¹³ As recent studies show that most IHs complete the proliferative phase by 5 months of age, the 2019 AAP CPG for IH management recommends that primary care clinicians refer infants with high-risk IHs to IH specialists by 1 month of age.^{11,14,15}) The IH management guideline from Europe, the US, Australia, and Japan all recommend oral propranolol as the first-line treatment for high-risk IHs.¹¹⁻¹³) The 2019 AAP CPG for IH management recommends topical timolol maleate application for small superficial IHs. In the Agency for Healthcare Research and Quality review of 2 large prospective multicenter randomized controlled trials (RCTs) and 4 cohort studies, the efficacy or estimated expected clearance of IHs was 96% when treated with propranolol, 62% when treated with topical timolol, 58% when treated with intralesional triamcinolone, and 43% when treated with oral steroids compared to 6% in the control group.^{9,11}

1. Oral propranolol

Propranolol, a nonselective beta-adrenergic receptor antagonist, has been used for several decades in the treatment of hypertension, ischemic heart disease, arrhythmias, heart failure, thyrotoxicosis, migraine, and glaucoma at a pediatric dosage of 1-5 mg/kg/day and maximum dosage up to 8-16 mg/kg/day.^{11,13)} After the first report on the successful treatment of IHs with oral propranolol⁵⁸⁾ followed by a large prospective multicenter RCT of 456 young infants with IHs in Europe and the US by Léauté-Labrèze et al, oral propranolol hydrochloride solution was approved by the U.S. Food and Drug Administration (FDA) and European Medicines Evaluation Agency in 2014 and Korean FDA in 2016 for the systemic treatment of proliferating IHs. 51,59) Oral propranolol therapy is now the gold standard therapy and first-line treatment for proliferating high-risk IHs.9,11-13,16-18,51,58,59) Propranolol hydrochloride is available in solution and tablet form, and its recommended dosage for IHs is 2-3 mg/kg/ day divided into 2 daily doses, although the best outcomes occur at 3 mg/kg/day divided into 2 daily doses when maintained for at least 6 months and often continued until 12 months of age or occasionally longer depending on IH size without increased side effects (Table 7).9,11-13,16,59,60) For most IHs, oral propranolol

Table 7. Summary of oral propranolol therapy in infantile hemangiomas

Indication	High-risk IHs
Contraindications	Neonates of 0–4 weeks of age, cardiogenic shock, sinus bradycardia, hypotension, AV block II–III degree, bronchial asthma, proneness to hypoglycemia, hypersensitivity to propranolol hydrochloride, potential drug interactions
Administration method	2–3 mg/kg/day #2 per oral (9–12 hours apart, during or after feeding), duration 6 months, often continues until 12 months of age
Indications for inpatient initiation	Infants < 2 months of age, weight < 3.5 kg, life-threatening IHs, IHs with comorbid conditions, PHACES syndrome
Inpatient setting	Daily dosage elevation from 1 mg/kg/day to 2 and 3 mg/kg/day with BP and HR monitoring at initiation and 1 and 2 hours
Outpatient clinic setting	Weekly dosage elevation from 1 mg/kg/day to 2 and 3 mg/kg/day with BP and HR monitoring at initiation and 1 and 2 hours

IH, infantile hemangioma; AV, atrioventricular; BP, blood pressure; HR, heart rate.

treatment ends around 12 months of age, but in very complex cases, treatment may last longer.¹²⁾ Some clinicians wean propranolol over 2 weeks to months,^{11,13,16)} but propranolol can be discontinued safely without weaning.¹²⁾

The mechanism of action of propranolol on IHs is unclear; however, the hypothesized mechanisms are the induction of vasoconstriction, angiogenesis inhibition by decreased VEGF and bFGF levels, induction of endothelial cell apoptosis, inhibition of nitric oxide production, and suppression of the reninangiotensin system.^{27,28,61-67})

The rare but serious side effects of propranolol are bradycardia (0.1%), hypotension (0.1%), hypoglycemia (0.6%), bronchospasm, and bronchial hyperreactivity (0.9%–12.9%). ^{9,11-13,16,27,51,68-74}) The common but nonserious side effects of propranolol are sleep disturbances (2%–18.5%), somnolence, irritability, diarrhea, constipation, and cold extremities.^{27,51,69,72-76})

Contraindications to propranolol therapy and indications for its inpatient initiation are summarized in Table 7.9,11-13,16) In inpatient setting, the dosage is initiated at 1 mg/kg/day divided into 2 doses with physical examination (pulmonary auscultation, liver palpation, neurodevelopment), heart rate (HR), and blood pressure (BP) monitoring at 1 and 2 hours after each dose. If the 1 mg/kg/day dose is tolerated, the dose is increased daily to 2 mg/kg/day divided into 2 doses the next day and finally to 3 mg/kg/day divided into 2 doses with the continuation of HR and BP monitoring at 1 and 2 hour after each dose.^{9,11-13,16,19,20,51} In the outpatient clinic setting, the dosage is initiated similarly as in the inpatient setting at 1 mg/kg/day divided into 2 doses on day 0, increase to 2 mg/kg/day divided into 2 doses on day 7, and finally to 3 mg/kg/day divided into 2 doses on day 14 with the similar physical examination, HR, and BP monitoring for 2 hours after the initiation dose and at day 7 and day 14 visits for the dosage increases.^{11,13,16,51,59} In both inpatient and outpatient settings, electrocardiography monitoring is recommended for patients with a history of arrhythmia and/or bradycardia, and blood glucose monitoring is recommended for infants who were preterm or small for gestational age, had failure to thrive, or had a history of hypoglycemia.^{11,13,51} In all situations, propranolol doses must be given 9-12 hours apart during or after feeding to minimize hypoglycemia.^{11,13,16,59} Propranolol therapy should be temporarily stopped if the child is in a state of prolonged fasting due to illness or vomiting.^{11,13,16} As propranolol is metabolized mainly by the liver, a serum aspartate aminotransferase and alanine aminotransferase evaluation is required before its initiation.⁵¹⁾ IHs usually respond with growth arrest and the start of involution within 2–4 weeks of oral propranolol treatment initiation.^{9,11-13,19,20,22,59}

Propranolol is superior to oral captopril at treating problematic IHs and to ibuprofen and paracetamol at treating ulcerated IHs.^{11,77)} No significant difference in efficacy was reported between the lipophilic nonselective beta-blocker propranolol and the hydrophilic selective beta-1 blocker atenolol.^{9,11,78)}

2. Topical timolol maleate

Topical timolol maleate, a nonselective β -adrenergic receptor antagonist, has been used for several decades in the treatment of pediatric glaucoma, and since 2010 in the treatment of IHs.^{9,16,52,79-85)} The 2019 AAP CPG for IH management states that timolol maleate 0.5% gel-forming ophthalmic solution may be topically applied to small, thin, and superficial IHs at a dose of 1–2 drops applied twice daily for 6–9 months until 12 months of age or occasionally longer depending on IH size.¹¹⁻¹³⁾ A reported 92.3% of IH patients showed improved lesion color, size, extent, and volume when treated with topical timolol for 6–9 months.⁷⁹⁾ Timolol can be detected in the blood or urine of some IH infants.^{86,87)} Adverse events including local irritation (mostly) and bronchospasm were observed in 3.4% of patients, and no patients discontinued timolol as a result.^{84,85)}

3. Corticosteroids

Systemic corticosteroid therapy may be considered in IH patients in whom propranolol is contraindicated or ineffective. ^{9,11-13,16} However, it is not recommended in cases of adverse events. ^{9,11-13,16} Oral prednisolone or prednisone at a dosage of 2–5 mg/kg/day divided into 3 daily doses for 4–12 weeks followed by gradual tapering and completion of therapy by 9–12 months of age have been used.⁸⁰ Treatment consisting of low-dose corticosteroids and propranolol is recommended for PHACES syndrome, which features an increased risk of stroke.^{11,13} Some small localized IHs on anatomic landmarks such as the lip or nose have been treated with the intralesional injection of triamcinolone and/or betamethasone at 4- to 6-week intervals.⁸⁸⁻⁹⁰

Corticosteroid therapy is consistently associated with ad-

verse events such as Cushingoid appearance, infection, growth retardation, hypertension, and mood changes, which are very harmful to young infants.^{9,11,91} In addition, intralesional triamcinolone may cause local complications such as fat and/ or dermal atrophy and pigmentation.⁸⁸⁻⁹⁰ Therefore, corticosteroid therapy is not recommended for young infants with IHs.^{9,11-13,16}

4. Other treatment

Sirolimus, an inhibitor of the mammalian target of rapamycin (mTOR), has potent antiangiogenic activity in Kaposiform hemangioendothelioma, complicated IHs, LMs, and VMs at a starting dosage of 0.8 mg/m² with the goal of achieving a trough level of 7–9 ng/mL in the early morning.^{5,8)} More RCTs demonstrating its safety and efficacy for IHs are required.⁸⁾

Interferon therapy is not recommended due to serious side effects such as spastic diplegia (25%).¹³⁾ Vincristine is not recommended either due to hematological side effects and the risk of peripheral neuropathy.¹³⁾

Laser treatment including PDL or surgical resection is not recommended as the first-line treatment for proliferating IHs.^{11-13,27)} PDL therapy or delayed surgery are recommended for the treatment of residual skin changes after IH involution.¹¹⁻¹³⁾ PDL therapy targets hemoglobin within the lesion and avoids thermal injury to the surrounding normal tissue.¹⁶⁾ PDL penetrates only the superficial dermis and may be effective at diminishing redness, but it does not affect the deeper elements of IHs.¹¹⁻¹³⁾ Pain, ulceration, atrophic scarring, and pigmentation may develop as side effects after laser therapy for IHs.^{11-13,27)}

Prognosis of IH

Approximately 10%–20% of IHs may develop serious complications requiring treatment such as ulceration, infection, bleeding, functional impairment, permanent disfigurement, hypothyroidism, and airway obstruction.^{11-13,16} An estimated 85%–90% of IHs involute spontaneously and do not need treatment, but 50%–70% of involuted IHs may leave behind residual skin changes such as telangiectasia, fibrofatty tissue, redundant skin, atrophy, scarring, hypopigmentation, or alopecia. ^{11-13,16} Among the referred untreated IH patients, *55*%–69% show permanent disfigurement.¹¹

Rebound growth may occur in 10%–25% of treated IHs during tapering or after stopping propranolol, but they usually respond if treated again with propranolol.^{22,59,92} Risk factors for IH relapse include discontinuation of therapy before 12 months of age, mixed or deep type, and female sex.⁹² The best responses are observed when IHs are superficial, thin (<1 mm thickness), and in infants 6 months old or younger.^{9,11,59} An estimated 7% of infants require subsequent treatment with oral propranolol.⁸⁵

Conclusions

As IHs are the most common benign tumor of infancy, developing in up to 10% of infants, and best diagnosed at 1 week to 1 month of age, primary care pediatricians are the first doctors to recognize and diagnose them. It is recommended that primary care pediatricians understand IHs and other VAs, monitor patients monthly during early infancy for IH growth and complications, and refer high-risk patients to IH specialists (pediatric hematology-oncologists in Korea) for treatment as early as 1 month of age. Oral propranolol therapy is currently the gold standard therapy for high-risk IHs.

See the commentary on "Infantile hemangioma: timely diagnosis and treatment" via https://doi.org/10.3345/cep.2021. 00752.

Footnotes

Conflicts of interest: No potential conflict of interest relevant to this article was reported.

ORCID:

Hye Lim Jung https://orcid.org/0000-0003-0601-510X

References

- International Society for the Study of Vascular Anomalies (ISSVA). ISSVA classification for vascular anomalies [Internet]. Milwaukee (WI): International Society for the Study of Vascular Anomalies (ISSVA); 2014 [updated 2018 May; cited 2021 Apr 2]. Available from: https://www. issva.org/UserFiles/file/ISSVA-Classification-2018.pdf.
- Sadick M, Muller-Wille R, Wildgruber M, Wohlgemuth WA. Vascular anomalies (Part I): classification and diagnostics of vascular anomalies. Rofo 2018;190:825-35.
- Kollipara R, Odhav A, Rentas KE, Rivard DC, Lowe LH, Dinneen L. Vascular anomalies in pediatric patients: updated classification, imaging, and therapy. Radiol Clin North Am 2013;51:659-72.
- Martinez-Lopez A, Salvador-Rodriguez L, Montero-Vilchez T, Molina-Leyva A, Tercedor-Sanchez J, Arias-Santiago S. Vascular malformations syndromes: an update. Curr Opin Pediatr 2019;31:747-53.
- Wildgruber M, Sadick M, Muller-Wille R, Wohlgemuth WA. Vascular tumors in infants and adolescents. Insights Imaging 2019;10:30.
- Monroe EJ. Brief description of ISSVA classification for radiologists. Tech Vasc Interv Radiol 2019;22:100628.
- Park M. Vascular anomaly: an updated review. Clin Pediatr Hematol Oncol 2019;26:6-11.
- Adams DM, Brandao LR, Peterman CM, Gupta A, Patel M, Fishman S, et al. Vascular anomaly cases for the pediatric hematologist oncologists-An interdisciplinary review. Pediatr Blood Cancer 2018 Jan;65(1). https:// doi.org/10.1002/pbc.26716. [Epub].
- Chinnadurai S, Snyder K, Sathe N, Fonnesbeck C, Morad A, Likis FE, et al. AHRQ comparative effectiveness reviews. Diagnosis and management of infantile hemangioma. Rockville (MD): Agency for Healthcare Research and Quality (US), 2016.
- Steiner JE, Drolet BA. Classification of vascular anomalies: an update. Semin Intervent Radiol 2017;34:225-32.
- 11. Krowchuk DP, Frieden IJ, Mancini AJ, Darrow DH, Blei F, Greene

AK, et al. Clinical practice guideline for the management of infantile hemangiomas. Pediatrics 2019;143:e20183475.

- 12. Smithson SL, Rademaker M, Adams S, Bade S, Bekhor P, Davidson S, et al. Consensus statement for the treatment of infantile haemangiomas with propranolol. Australas J Dermatol 2017;58:155-9.
- Hoeger PH, Harper JI, Baselga E, Bonnet D, Boon LM, Ciofi Degli Atti M, et al. Treatment of infantile haemangiomas: recommendations of a European expert group. Eur J Pediatr 2015;174:855-65.
- 14. Tollefson MM, Frieden IJ. Early growth of infantile hemangiomas: what parents' photographs tell us. Pediatrics 2012;130:e314-20.
- Chang LC, Haggstrom AN, Drolet BA, Baselga E, Chamlin SL, Garzon MC, et al. Growth characteristics of infantile hemangiomas: implications for management. Pediatrics 2008;122:360-7.
- Darrow DH, Greene AK, Mancini AJ, Nopper AJ. Diagnosis and management of infantile hemangioma. Pediatrics 2015;136:e1060-104.
- Mimura H, Akita S, Fujino A, Jinnin M, Ozaki M, Osuga K, et al. Japanese clinical practice guidelines for vascular anomalies 2017. J Dermatol 2020;47:e138-83.
- Mimura H, Akita S, Fujino A, Jinnin M, Ozaki M, Osuga K, et al. Japanese clinical practice guidelines for vascular anomalies 2017. Pediatr Int 2020;62:257-304.
- Chung SH, Park DH, Jung HL, Shim JW, Kim DS, Shim JY, et al. Successful and safe treatment of hemangioma with oral propranolol in a single institution. Korean J Pediatr 2012;55:164-70.
- Kim KM, Min DH, Jung HL, Shim JW, Kim DS, Shim JY, et al. Propranolol as a first-line treatment for pediatric hemangioma: outcome of a single institution over one year. Clin Pediatr Hematol Oncol 2016; 23:97-104.
- Park M, Jung HL, Shim YJ, Kim HS, Yoon HS, Park SK, et al. Serum cytokine profiles in infants with infantile hemangiomas on oral propranolol treatment: VEGF and bFGF, potential biomarkers predicting clinical outcomes. Pediatr Res 2020;88:749-55.
- Yun YJ, Gyon YH, Yang S, Lee YK, Park J, Park M. A prospective study to assess the efficacy and safety of oral propranolol as first-line treatment for infantile superficial hemangioma. Korean J Pediatr 2015;58:484-90.
- Lee JW, Jung HL, Shim JW, Kim DS, Shim JY, Park MS, et al. A case of Kasabach-Merritt syndrome successfully treated with interferon-alpha 2b and propranolol. Clin Pediatr Hematol Oncol 2015;22:161-6.
- Mahajan P, Margolin J, Iacobas I. Kasabach-Merritt Phenomenon: classic presentation and management options. Clin Med Insights Blood Disord 2017;10:1179545X17699849.
- 25. Johnson EF, Davis DM, Tollefson MM, Fritchie K, Gibson LE. Vascular tumors in infants: case report and review of clinical, histopathologic, and immunohistochemical characteristics of infantile hemangioma, pyogenic granuloma, noninvoluting congenital hemangioma, tufted angioma, and Kaposiform hemangioendothelioma. Am J Dermatopathol 2018;40: 231-9.
- 26. George A, Mani V, Noufal A. Update on the classification of hemangioma. J Oral Maxillofac Pathol 2014;18:S117-20.
- 27. Chen ZY, Wang QN, Zhu YH, Zhou LY, Xu T, He ZY, et al. Progress in the treatment of infantile hemangioma. Ann Transl Med 2019;7:692.
- Itinteang T, Withers AH, Davis PF, Tan ST. Biology of infantile hemangioma. Front Surg 2014;1:38.
- 29. Smith CJF, Friedlander SF, Guma M, Kavanaugh A, Chambers CD. Infantile hemangiomas: an updated review on risk factors, pathogenesis, and treatment. Birth Defects Res 2017;109:809-15.
- Greenberger S, Bischoff J. Pathogenesis of infantile haemangioma. Br J Dermatol 2013;169:12-9.
- Couto RA, Maclellan RA, Zurakowski D, Greene AK. Infantile hemangioma: clinical assessment of the involuting phase and implications for management. Plast Reconstr Surg 2012;130:619-24.
- Baselga E, Roe E, Coulie J, Muñoz FZ, Boon LM, McCuaig C, et al. Risk factors for degree and type of sequelae after involution of untreated hemangiomas of infancy. JAMA Dermatol 2016;152:1239-43.
- 33. Huang SA, Tu HM, Harney JW, Venihaki M, Butte AJ, Kozakewich HP, et al. Severe hypothyroidism caused by type 3 iodothyronine deiodinase in infantile hemangiomas. N Engl J Med 2000;343:185-9.

- 34. Ma EH, Robertson SJ, Chow CW, Bekhor PS. Infantile hemangioma with minimal or arrested growth: further observations on clinical and histopathologic findings of this unique but underrecognized entity. Pediatr Dermatol 2017;34:64-71.
- Orlow SJ, Isakoff MS, Blei F. Increased risk of symptomatic hemangiomas of the airway in association with cutaneous hemangiomas in a "beard" distribution. J Pediatr 1997;131:643-6.
- Uthurriague C, Boccara O, Catteau B, Fayoux P, Léauté-Labrèze C, Chiaverini C, et al. Skin patterns associated with upper airway infantile haemangiomas: a retrospective multicentre study. Acta Derm Venereol 2016;96:963-6.
- 37. Sherrington CA, Sim DK, Freezer NJ, Robertson CF. Subglottic haemangioma. Arch Dis Child 1997;76:458-9.
- Sie KC, McGill T, Healy GB. Subglottic hemangioma: ten years' experience with the carbon dioxide laser. Ann Otol Rhinol Laryngol 1994;103:167-72.
- Kulungowski AM, Alomari AI, Chawla A, Christison-Lagay ER, Fishman SJ. Lessons from a liver hemangioma registry: subtype classification. J Pediatr Surg 2012;47:165-70.
- Rialon KL, Murillo R, Fevurly RD, Kulungowski AM, Christison-Lagay ER, Zurakowski D, et al. Risk factors for mortality in patients with multifocal and diffuse hepatic hemangiomas. J Pediatr Surg 2015;50:837-41.
- Horii KA, Drolet BA, Baselga E, Frieden IJ, Metry DW, Morel KD, et al. Risk of hepatic hemangiomas in infants with large hemangiomas. Arch Dermatol 2010;146:201-3.
- Schwartz SR, Blei F, Ceisler E, Steele M, Furlan L, Kodsi S. Risk factors for amblyopia in children with capillary hemangiomas of the eyelids and orbit. J AAPOS 2006;10:262-8.
- Herlihy EP, Kelly JP, Sidbury R, Perkins JA, Weiss AH. Visual acuity and astigmatism in periocular infantile hemangiomas treated with oral betablocker versus intralesional corticosteroid injection. J AAPOS 2016; 20:30-3.
- 44. Frank RC, Cowan BJ, Harrop AR, Astle WF, McPhalen DF. Visual development in infants: visual complications of periocular haemangiomas. J Plast Reconstr Aesthet Surg 2010;63:1-8.
- 45. Thomas MW, Burkhart CN, Vaghani SP, Morrell DS, Wagner AM. Failure to thrive in infants with complicated facial hemangiomas. Pediatr Dermatol 2012;29:49-52.
- Chamlin SL, Haggstrom AN, Drolet BA, Baselga E, Frieden IJ, Garzon MC, et al. Multicenter prospective study of ulcerated hemangiomas. J Pediatr 2007;151:684-9, 689.e1.
- 47. Shin HT, Orlow SJ, Chang MW. Ulcerated haemangioma of infancy: a retrospective review of 47 patients. Br J Dermatol 2007;156:1050-2.
- Garzon MC, Epstein LG, Heyer GL, Frommelt PC, Orbach DB, Baylis AL, et al. PHACE syndrome: consensus-derived diagnosis and care recommendations. J Pediatr 2016;178:24-33.e2.
- Haggstrom AN, Garzon MC, Baselga E, Chamlin SL, Frieden IJ, Holland K, et al. Risk for PHACE syndrome in infants with large facial hemangiomas. Pediatrics 2010;126:e418-26.
- Iacobas I, Burrows PE, Frieden IJ, Liang MG, Mulliken JB, Mancini AJ, et al. LUMBAR: association between cutaneous infantile hemangiomas of the lower body and regional congenital anomalies. J Pediatr 2010; 157:795-801.e1-7.
- Léaute-Labrèze C, Boccara O, Degrugillier-Chopinet C, Mazereeuw-Hautier J, Prey S, Lebbé G, et al. Safety of oral propranolol for the treatment of infantile hemangioma: a systematic review. Pediatrics 2016; 138:e20160353.
- 52. Chakkittakandiyil A, Phillips R, Frieden IJ, Siegfried E, Lara-Corrales I, Lam J, et al. Timolol maleate 0.5% or 0.1% gel-forming solution for infantile hemangiomas: a retrospective, multicenter, cohort study. Pediatr Dermatol 2012;29:28-31.
- 53. Rialon KL, Murillo R, Fevurly RD, Kulungowski AM, Zurakowski D, Liang M, et al. Impact of screening for hepatic hemangiomas in patients with multiple cutaneous infantile hemangiomas. Pediatr Dermatol 2015; 32:808-12.
- 54. Hammer J, Seront E, Duez S, Dupont S, Van Damme A, Schmitz S, et al.

Sirolimus is efficacious in treatment for extensive and/or complex slowflow vascular malformations: a monocentric prospective phase II study. Orphanet J Rare Dis 2018;13:191.

- 55. Adams DM, Trenor CC 3rd, Hammill AM, Vinks AA, Patel MN, Chaudry G, et al. Efficacy and safety of sirolimus in the treatment of complicated vascular anomalies. Pediatrics 2016;137:e20153257.
- 56. Dong J, Han D, Wang D, Lu H, Wang X. Efficacy and safety of sirolimus in the treatment of vascular malformations: a protocol for systematic review and meta-analysis. Medicine (Baltimore) 2020;99:e22596.
- 57. Ozeki M, Asada R, Saito AM, Hashimoto H, Fujimura T, Kuroda T, et al. Efficacy and safety of sirolimus treatment for intractable lymphatic anomalies: a study protocol for an open-label, single-arm, multicenter, prospective study (SILA). Regen Ther 2019;10:84-91.
- Léauté-Labrèze C, Dumas de la Roque E, Hubiche T, Boralevi F, Thambo JB, Taïeb A. Propranolol for severe hemangiomas of infancy. N Engl J Med 2008;358:2649-51.
- Léauté-Labrèze C, Hoeger P, Mazereeuw-Hautier J, Guibaud L, Baselga E, Posiunas G, et al. A randomized, controlled trial of oral propranolol in infantile hemangioma. N Engl J Med 2015;372:735-46.
- Fay A, Nguyen J, Waner M. Conceptual approach to the management of infantile hemangiomas. J Pediatr 2010;157:881-8.e1-5.
- Dai Y, Hou F, Buckmiller L, Fan CY, Saad A, Suen J, et al. Decreased eNOS protein expression in involuting and propranolol-treated hemangiomas. Arch Otolaryngol Head Neck Surg 2012;138:177-82.
- Greenberger S, Bischoff J. Infantile hemangioma-mechanism(s) of drug action on a vascular tumor. Cold Spring Harb Perspect Med 2011;1:a006460.
- 63. Drolet BA, Frommelt PC, Chamlin SL, Haggstrom A, Bauman NM, Chiu YE, et al. Initiation and use of propranolol for infantile hemangioma: report of a consensus conference. Pediatrics 2013;131:128-40.
- 64. Sans V, de la Roque ED, Berge J, Grenier N, Boralevi F, Mazereeuw-Hautier J, et al. Propranolol for severe infantile hemangiomas: follow-up report. Pediatrics 2009;124:e423-31.
- 65. Pan WK, Li P, Guo ZT, Huang Q, Gao Y. Propranolol induces regression of hemangioma cells via the down-regulation of the PI3K/Akt/eNOS/ VEGF pathway. Pediatr Blood Cancer 2015;62:1414-20.
- 66. Ji Y, Chen S, Xu C, Li L, Xiang B. The use of propranolol in the treatment of infantile haemangiomas: an update on potential mechanisms of action. Br J Dermatol 2015;172:24-32.
- 67. Sharifpanah F, Saliu F, Bekhite MM, Wartenberg M, Sauer H. β-Adrenergic receptor antagonists inhibit vasculogenesis of embryonic stem cells by downregulation of nitric oxide generation and interference with VEGF signalling. Cell Tissue Res 2014;358:443-52.
- 68. Raphael MF, Breugem CC, Vlasveld FA, de Graaf M, Slieker MG, Pasmans SG, et al. Is cardiovascular evaluation necessary prior to and during beta-blocker therapy for infantile hemangiomas?: a cohort study. J Am Acad Dermatol 2015;72:465-72.
- Prey S, Voisard JJ, Delarue A, Lebbe G, Taïeb A, Leaute-Labreze C, et al. Safety of propranolol therapy for severe infantile hemangioma. JAMA 2016;315:413-5.
- Xu DP, Cao RY, Xue L, Sun NN, Tong S, Wang XK. Treatment of severe infantile hemangiomas with propranolol: an evaluation of the efficacy and effects of cardiovascular parameters in 25 consecutive patients. J Oral Maxillofac Surg 2015;73:430-6.
- Liu LS, Sokoloff D, Antaya RJ. Twenty-four-hour hospitalization for patients initiating systemic propranolol therapy for infantile hemangiomas--is it indicated? Pediatr Dermatol 2013;30:554-60.
- 72. Chang L, Ye X, Qiu Y, Ma G, Jin Y, Chen H, et al. Is propranolol safe and effective for outpatient use for infantile hemangioma? A prospective study of 679 cases from one center in China. Ann Plast Surg 2016;76:559-63.
- Tang LY, Hing JW, Tang JY, Nishikawa H, Shahidullah H, Browne F, et al. Predicting complications with pretreatment testing in infantile haemangioma treated with oral propranolol. Br J Ophthalmol 2016; 100:902-6.

- 74. Stringari G, Barbato G, Zanzucchi M, Marchesi M, Cerasoli G, Tchana B, et al. Propranolol treatment for infantile hemangioma: a case series of sixty-two patients. Pediatr Med Chir 2016;38:113.
- 75. Ge J, Zheng J, Zhang L, Yuan W, Zhao H. Oral propranolol combined with topical timolol for compound infantile hemangiomas: a retrospective study. Sci Rep 2016;6:19765.
- Ng M, Knuth C, Weisbrod C, Murthy A. Propranolol therapy for problematic infantile hemangioma. Ann Plast Surg 2016;76:306-10.
- 77. Zaher H, Rasheed H, El-Komy MM, Hegazy RA, Gawdat HI, Abdel Halim DM, et al. Propranolol versus captopril in the treatment of infantile hemangioma (IH): a randomized controlled trial. J Am Acad Dermatol 2016;74:499-505.
- Liu Z, Wu C, Song D, Wang L, Li J, Wang C, et al. Atenolol vs. propranolol for the treatment of infantile haemangiomas: a systematic review and meta-analysis. Exp Ther Med 2020;20:1644-52.
- Chan H, McKay C, Adams S, Wargon O. RCT of timolol maleate gel for superficial infantile hemangiomas in 5- to 24-week-olds. Pediatrics 2013;131:e1739-47.
- Chinnadurai S, Fonnesbeck C, Snyder KM, Sathe NA, Morad A, Likis FE, et al. Pharmacologic interventions for infantile hemangioma: a metaanalysis. Pediatrics 2016;137:e20153896.
- Ni N, Langer P, Wagner R, Guo S. Topical timolol for periocular hemangioma: report of further study. Arch Ophthalmol 2011;129:377-9.
- Moehrle M, Léauté-Labrèze C, Schmidt V, Röcken M, Poets CF, Goelz R. Topical timolol for small hemangiomas of infancy. Pediatr Dermatol 2013;30:245-9.
- Danarti R, Ariwibowo L, Radiono S, Budiyanto A. Topical timolol maleate 0.5% for infantile hemangioma: its effectiveness compared to ultrapotent topical corticosteroids - a single-center experience of 278 cases. Dermatology 2016;232:566-71.
- Püttgen K, Lucky A, Adams D, Pope E, McCuaig C, Powell J, et al. Topical timolol maleate treatment of infantile hemangiomas. Pediatrics 2016;138:e20160355.
- Frieden IJ, Eichenfield LF, Esterly NB, Geronemus R, Mallory SB. Guidelines of care for hemangiomas of infancy. American Academy of Dermatology Guidelines/Outcomes Committee. J Am Acad Dermatol 1997;37:631-7.
- Frommelt P, Juern A, Siegel D, Holland K, Seefeldt M, Yu J, et al. Adverse events in young and preterm infants receiving topical timolol for infantile hemangioma. Pediatr Dermatol 2016;33:405-14.
- Weibel L, Barysch MJ, Scheer HS, Königs I, Neuhaus K, Schiestl C, et al. Topical timolol for infantile hemangiomas: evidence for efficacy and degree of systemic absorption. Pediatr Dermatol 2016;33:184-90.
- Prasetyono TO, Djoenaedi I. Efficacy of intralesional steroid injection in head and neck hemangioma: a systematic review. Ann Plast Surg 2011;66:98-106.
- Chen MT, Yeong EK, Horng SY. Intralesional corticosteroid therapy in proliferating head and neck hemangiomas: a review of 155 cases. J Pediatr Surg 2000;35:420-3.
- Buckmiller LM, Francis CL, Glade RS. Intralesional steroid injection for proliferative parotid hemangiomas. Int J Pediatr Otorhinolaryngol 2008;72:81-7.
- Goyal R, Watts P, Lane CM, Beck L, Gregory JW. Adrenal suppression and failure to thrive after steroid injections for periocular hemangioma. Ophthalmology 2004;111:389-95.
- 92. Shah SD, Baselga E, McCuaig C, Pope E, Coulie J, Boon LM, et al. Rebound growth of infantile hemangiomas after propranolol therapy. Pediatrics 2016;137:e2015175.

How to cite this article: Jung HL. Update on infantile hemangioma. Clin Exp Pediatr 2021;64:559-72. https://doi. org/10.3345/cep.2020.02061